

## RESEARCH ARTICLE

# Expression and Significance of Hypoxia Inducible Factor-1 $\alpha$ and Lysyl Oxidase in Non-small Cell Lung Cancer

Wei Ping, Wen-Yang Jiang, Wen-Shu Chen, Wei Sun, Xiang-Ning Fu\*

### Abstract

**Object:** To detect expression of hypoxia inducible factor-1 $\alpha$  (HIF-1 $\alpha$ ) and lysyl oxidase (LOX) in non-small cell lung cancer (NSCLC) and explore their roles in prognosis. **Methods:** The mRNA levels of HIF-1 $\alpha$  and LOX were investigated by real-time reverse-transcriptase polymerase chain reaction in 40 cases of tumour and paired normal tissues. In addition, protein expression of HIF-1 $\alpha$  and LOX was examined by immunohistochemistry in 82 cases of tumour and 45 paired normal tissues. The relationship between HIF-1 $\alpha$  or LOX and clinicopathologic characteristics, as well as the correlation between HIF-1 $\alpha$  and LOX, were also examined. Kaplan-Meier survival curves and the log-rank test were used to analyze progression-free survival. **Results:** HIF-1 $\alpha$  or LOX mRNA levels in tumor tissues was significantly higher than those in paired normal tissues ( $p < 0.01$ ). Positive HIF-1 $\alpha$  or LOX protein expression in tumor tissues was noted in 46/82 (56.1%) and 49/82 (59.8%) of the cases, respectively, being significantly higher than those in paired normal tissues ( $p < 0.05$ ). There was significant correlation between the expression of HIF-1 $\alpha$  or LOX and tumor size, lymph node metastasis and pathological stage ( $p < 0.05$ ). The expression of HIF-1 $\alpha$  and LOX had a significant inverse impact on survival of patients with NSCLC. **Conclusion:** HIF-1 $\alpha$  and LOX may play a pivotal role in the development of NSCLC, and may act in synergy to promote the progression of NSCLC.

**Keywords:** HIF-1 $\alpha$  - LOX - NSCLC - prognosis

*Asian Pacific J Cancer Prev*, **14** (6), 3613-3618

### Introduction

Lung cancer is the leading cause of cancer death worldwide (Siegel et al., 2011). Non-small cell lung cancer (NSCLC) accounts for approximately 85% of all lung cancers. Despite diagnostic and therapeutic advances, the prognosis of lung cancer is still poor, with a 5-year survival rate of 17% (Siegel et al., 2012). Approximately half of radical resected NSCLC relapse with metastasis within 5 years, indicating that tumor cells invasion, migration and micrometastases may occur before surgical treatment and that the TNM classification alone may be insufficient to precisely predict which resected tumors are more likely to relapse with metastasis (Gu et al., 2002). Therefore, understanding the molecular biology of NSCLC is important for diagnosis, prevention and treatment of NSCLC.

A developing body of evidences has shown that hypoxia inducible factor-1 $\alpha$  (HIF-1 $\alpha$ ) is involved in crucial aspects of cancer biology, including angiogenesis, proliferation, energy metabolism and invasion (Hiraki et al., 2012; Schito et al., 2012; Zhao et al., 2012; Cheng et al., 2013). Although the relevance of HIF-1 $\alpha$  on the prognosis in NSCLC has been investigated, conflicting results have been reported from different laboratories (Volm et al., 2000; Hiram et al., 2004; Swinson et al.,

2004; Hung et al., 2009; Park et al., 2011). This suggests that the application of HIF-1 $\alpha$  alone as an independent predictor of prognosis might be invalid, and in combination with other tumor markers should be considered.

Recently, lysyl oxidase (LOX) has been identified as an important regulator of hypoxia induced tumor progression via an HIF-1 $\alpha$ -dependent mechanism in a range of cancers, such as head and neck carcinomas (Le et al., 2007), colon (Tammali et al., 2011), breast (Wong et al., 2012) and prostate (Stewart et al., 2009). The primary function of LOX is the covalent cross-linking of collagens or elastin in extracellular matrix (ECM). The formation of collagens or elastin cross-links leads to an increase in structural integrity and tensile strength, which play an important role in normal connective tissue function and embryonic development (Payne et al., 2007). Therefore, aberrant LOX expression or enzymatic activity leads to a series of disease predominantly associated with the ECM, as well as in many human cancers. Increasing evidences have shown that LOX is linked to increased invasion and migration of hypoxic NSCLC cell lines in vitro (Sahlgren et al., 2008; Gao et al., 2010; Wei et al., 2012). However, whether there is some association between HIF-1 $\alpha$  and LOX, and what role HIF-1 $\alpha$  and LOX play in NSCLC has not previously been investigated.

In this study, we conducted an exploratory analysis

*Department of Thoracic Surgery, Tongji Hospital, Tongji Medical College, Huazhong University of Science and Technology, Wuhan, Hubei, China* \*For correspondence: [fxn@yahoo.cn](mailto:fxn@yahoo.cn)

to investigate the expression of HIF-1 $\alpha$  and LOX in NSCLC patients by real-time polymerase chain reaction (RT-PCR) and immunohistochemical (IHC) methods. The association between HIF-1 $\alpha$  and LOX, and impact of their expression on NSCLC patients' survival were analyzed.

## Materials and Methods

### *Patients and samples*

In this study, samples of NSCLC tissues and paired normal tissues (5cm away from the malignant tissue) was obtained from 91 consecutive patients with NSCLC, who underwent anatomic resection at Tongji Hospital, Tongji Medical College, Huazhong University of Science and Technology, between March 2008 and February 2011. All samples were divided into two parts immediately after removed from patients, one was fixed in 4% buffered formaldehyde and embedded in paraffin wax for IHC, and the other was put into liquid nitrogen for RT-PCR. Of these patients, 4 were excluded due to death within 60 days of surgery to reduce the confounding variable of perioperative mortality. The 60-day cut-point was used in our study as it has been used to exclude postoperative mortality in several previous studies performed on this patient series and other IHC and surgical studies in NSCLC (Giatromanolaki et al., 2001; Swinson et al., 2004). 5 patients who had recurrent NSCLC or received chemoradiotherapy before resection were also excluded from the study. Of the 82 included patients, 48 were male and 34 were female. There were 47 adenocarcinoma and 35 squamous carcinoma. The median age at surgery was 58.5 years (range: 39-75). The final staging was based on the histopathology report and the findings at surgery. Among 82 patients, 28 were well differentiated, 28 were moderately differentiated, and 26 were poorly differentiated. TNM classification was performed according to 7th edition of AJCC TNM classification. 41 patients had lymph node metastases. 27 patients were at stage I, 23 patients were at stage II and 32 patients were at stage IIIA. Appropriate chemoradiotherapy were administered as indicated. The clinical end point used in this study was the time to progression free survival (PFS). The procedure had been approved by the Ethics Committee of Tongji Hospital, Tongji Medical College.

### *RNA isolation, reverse transcription and real-time PCR*

The total RNA of NSCLC and paired normal tissues were extracted using Trizol (Invitrogen, USA) according to the manufacturer's protocol. The concentration of RNA was measured by ultraviolet spectrophotometer. Three micrograms of RNA was used for reverse transcription. HIF-1 $\alpha$ , LOX and  $\beta$ -actin genes were amplified in a fluorescence reader Roche LightCycler 480 system. The amplification was carried out in a total volume of 15 $\mu$ l containing 7.5 $\mu$ l TransStart Eco Green qPCR SuperMix (TransGen Biotech, China), 4.9 $\mu$ l sterile water, 2 $\mu$ l cDNA and 0.3 $\mu$ l of each primer. The primer sequences for HIF-1 $\alpha$  gene were as follows: 5'-TGAGCCAGAAGAACTTTTAG-3' (forward) and 5'-AGACATATCCACCTCTTTTG-3' (reverse); the primer sequences for LOX gene were:

5'-CCTGGTTCCTGAATCTGACT-3' (forward) and 5'-CTTCAGAACCAGGCACTG-3' (reverse); and the primer sequences for  $\beta$ -actin gene were: 5'-GCAAATGCTTCTAGGCGGAC-3' (forward) and 5'-GCTGTCACCTTCACCGTTCC-3' (reverse). Cycling conditions were as follows: initial denaturation at 95 $^{\circ}$ C for 10min, followed by 40 cycles at 95 $^{\circ}$ C for 30s, at 60 $^{\circ}$ C for 30s, at 72 $^{\circ}$ C for 30s. The negative control was performed using normal NSCLC tissues taken far away from the tumor tissues. Each experiment was carried out in triplicate using  $\beta$ -actin as an internal standard. The relative expression of the mRNA was calculated with the following formula: Ratio=2 $^{-\Delta Ct}$ , in which  $\Delta Ct$ =(Ct target gene-Ct  $\beta$ -actin).

### *Immunohistochemistry*

IHC was performed by the standard Streptavidin/Peroxidase method (Streptavidin/Peroxidase immunohistochemical kit, Fuzhou Maixin Biotechnology Co. Ltd, Fujian, China). Each 4- $\mu$ m-thick section was deparaffinized in xylene and rehydrated through a series of graded ethanol. Antigen retrieval was performed by microwaving the slides in citrate buffer (pH=9.0) for 15min at 95 $^{\circ}$ C and was then cooled to room temperature. Endogenous peroxidase activity was blocked by incubation in 3% hydrogen peroxide for 20min. After washed in 0.1M phosphate-buffered saline (PBS, pH=7.4), non-specific binding sites were blocked with normal goat serum for 30min at room temperature. The sections were then exposed to the primary antibody (rabbit monoclonal anti-HIF-1 $\alpha$ , 1:100, Epitomics, CA, USA; rabbit monoclonal anti-LOX, 1:400, Novus Biological, Inc., Littleton, CO, USA) overnight at 4 $^{\circ}$ C. After washing in PBS, the slides were incubated with a biotinylated anti-rabbit secondary antibody for 60min at room temperature, and finally incubated in streptavidin-biotin peroxidase complex solution for 20min at room temperature. The slides were visualized with diaminobenzidine-tetrahydrochloride (DAB kit, Zhonshan Goldenbridge Biological Technology Co., LTD, Beijing, China). After washed in water, the slides were lightly counterstained with hematoxylin. Negative controls were performed without the primary antibodies.

The tumors were scored independently by two investigators (Chen WS and Jiang WY) who were blinded to the patient's clinical data. The assessment of HIF-1 $\alpha$  and LOX expression was based on the percentage of stained tumor cells and the staining intensity. At least 3 different fields ( $\times$ 400) were examined. The staining intensity was rated as follows: 0=negative; 1=weak; 2=moderate; 3=strong staining intensity. The percentage of positive tumor cells was rated as follows: 1=1 to 10%; 2=11%-50%; 3=51%-80%; 4=81% to 100%. Points for staining intensity and percentage of positive tumor cells were added and the overall score were grouped into four categories: negative,  $\leq$ 10% of tumor cells stained positive, regardless of intensity; weak expression=3; moderate expression=4 to 5; and strong expression=6 to 7. Moderate and strong expression was rated as positive, while weak expression was rated as negative for analysis. Specimens scored differently by the two investigators

were reevaluated and then classified according to the best assessment of the observers. The criteria of evaluation were determined as described by previous reports (Albinger-Hegyí et al., 2010; Zhang et al., 2010).

#### Statistical analysis

Statistical analysis was performed using SPSS statistical software 11.0 for windows. Data were presented as mean  $\pm$  standard deviation. Difference/correlations between two groups were assessed by student's t test,  $\chi^2$  test, and Pearson's correlation test. Survival curves were calculated using the Kaplan-Meier method and the statistical significance was assessed using the log-rank test. Differences at  $p < 0.05$  were considered to be statistically significant.



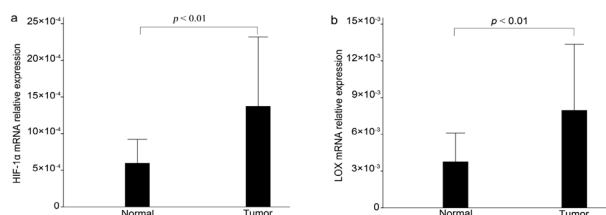

**Figure 1. HIF-1 $\alpha$  and LOX mRNA Expression Levels in NSCLC Tumor Tissues and Paired Normal Tissues.**

Real-time reverse-transcriptase polymerase chain reaction was performed to examine the mRNA levels. (a) The result of statistical analysis for HIF-1 $\alpha$  mRNA in 40 cases of tumor tissues and paired normal tissues. (b) The result of statistical analysis for LOX mRNA in 40 cases of tumor tissues and paired normal tissues. Values are means  $\pm$  SD

**Table 1. Expression of LOX and HIF-1 $\alpha$  Protein in NSCLC Tumor Tissues and Paired Normal Tissues**

	n	HIF-1 $\alpha$ protein		LOX protein	
		positive	p value	positive	p value
Tumor tissues	82	46	<0.01	49	<0.01
Normal tissues	45	13		14	

**Table 2. The Relationship of Between LOX/ HIF-1 $\alpha$  and Clinicopathological Characteristics**

	HIF-1 $\alpha$ mRNA		HIF-1 $\alpha$ protein			LOX mRNA		LOX protein		
	mean $\pm$ SD ( $\times 10^{-3}$ )	p value	+	-	p value	mean $\pm$ SD ( $\times 10^{-3}$ )	p value	+	-	p value
Age										
<60	1.48 $\pm$ 0.88	0.41	28	16	0.14	8.56 $\pm$ 5.42	0.42	28	16	0.44
$\geq 60$	1.23 $\pm$ 1.05		18	20		7.13 $\pm$ 5.42		21	17	
Gender										
Male	1.31 $\pm$ 0.89	0.59	27	21	0.97	8.54 $\pm$ 5.41	0.36	30	18	0.55
Female	1.48 $\pm$ 1.07		19	15		6.88 $\pm$ 5.40		19	15	
Pathological type										
Squamous	1.56 $\pm$ 0.82	0.33	20	15	0.87	9.58 $\pm$ 5.91	0.14	24	11	0.16
Adenocarcinoma	1.26 $\pm$ 1.02		26	21		6.98 $\pm$ 4.93		25	22	
Differentiation										
Well+Moderate	1.29 $\pm$ 0.93	0.50	30	26	0.50	7.31 $\pm$ 5.62	0.39	35	21	0.46
Poor	1.49 $\pm$ 0.98		16	10		8.83 $\pm$ 5.11		14	12	
Tumor size (cm)										
$\leq 3$	0.87 $\pm$ 0.66	0.02	11	18	0.01	5.29 $\pm$ 3.75	0.03	11	18	0.00
$> 3$	1.61 $\pm$ 0.98		35	18		9.24 $\pm$ 5.65		38	15	
Lymph node metastasis										
No	0.99 $\pm$ 0.63	0.02	18	23	0.03	5.93 $\pm$ 4.03	0.03	18	23	0.00
Yes	1.65 $\pm$ 1.06		28	13		9.46 $\pm$ 5.86		31	10	
Pathological stage										
I	0.78 $\pm$ 0.39	0.00	10	17	0.02	4.77 $\pm$ 4.17	0.01	11	16	0.01
II+III	1.63 $\pm$ 1.01		36	19		9.32 $\pm$ 5.34		38	17	

## Results

### HIF-1 $\alpha$ is overexpressed in NSCLC

HIF-1 $\alpha$  expression at the mRNA level was investigated in 40 NSCLC by RT-PCR. 34 out of 40 NSCLC (85%) showed increased HIF-1 $\alpha$  mRNA in their tumor tissues than paired normal tissues. In tumor tissues, the mean level of HIF-1 $\alpha$  mRNA was  $(1.37 \pm 0.95) \times 10^{-3}$ , which was significantly higher than that observed in paired normal tissues  $[(0.59 \pm 0.33) \times 10^{-3}, p < 0.01, \text{Figure 1a}]$ . IHC result showed that the protein expression of HIF-1 $\alpha$  in tumor tissues was localized in nuclear (Figure 2a), and is significantly higher than that in paired normal tissues (56.1% vs 28.9%,  $p < 0.01, \text{Table 1}$ ). Relationship between HIF-1 $\alpha$  expression and clinicopathological characteristics were investigated at both the mRNA and protein levels.



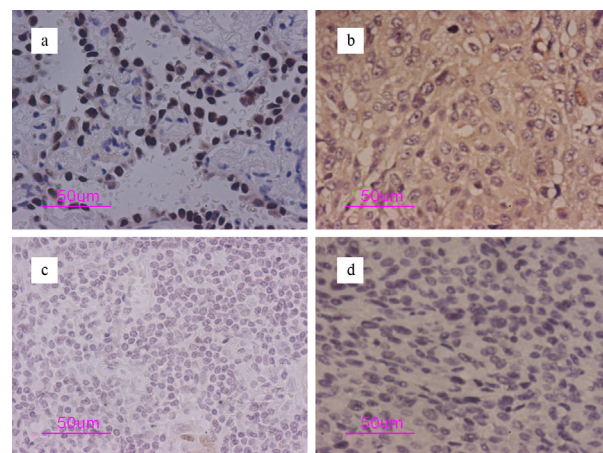

**Figure 2. Nuclear Localization of HIF-1 $\alpha$  and Cytoplasm Localization of LOX in NSCLC.** Immunohistochemistry was performed to examine the expression of LOX and HIF-1 $\alpha$  protein in tumor tissues (SP $\times 400$ ). (a) Positive expression of HIF-1 $\alpha$  protein in NSCLC. (b) Positive expression of LOX in NSCLC. (c) Negative expression of HIF-1 $\alpha$  protein in NSCLC. (d) Negative expression of LOX protein in NSCLC





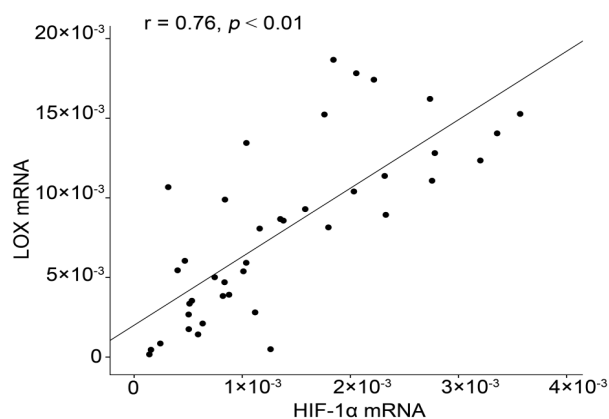

**Figure 3. The Positive Correlation Between LOX mRNA and HIF-1 $\alpha$  mRNA**

High HIF-1 $\alpha$  expression showed significant correlations with tumor size, lymph node metastasis and pathological stage ( $p < 0.05$ , Table 2).

#### *LOX is overexpressed in NSCLC*

We continued to detect LOX mRNA level in NSCLC, and found that 32 out of 40 NSCLC (80%) showed higher LOX mRNA in their tumor tissues than its paired normal tissues. The mean level of LOX mRNA in tumor tissues was  $(7.95 \pm 5.40) \times 10^{-3}$ , and it was  $(3.77 \pm 2.34) \times 10^{-3}$  in paired normal tissues. The LOX mRNA level in tumor tissues were significantly higher than that observed in paired normal tissues ( $p < 0.01$ , Figure 1b). Expression of LOX in NSCLC at the protein level was investigated by IHC, and we found that LOX protein was localized in cytoplasm of tumor cells (Figure 2b). The result showed that the expression of LOX was 59.8% (49/82) in cancerous tissues, which was significant higher than that in paired normal tissues (59.8% vs 31.1%,  $p < 0.01$ , Table 1). When we analyzed the relationship between LOX and clinicopathological characteristics, we found that the expression of LOX protein was significantly correlated with tumor size, lymph node involvement and pathological stage ( $p < 0.05$ , Table 2).

#### *Correlation of HIF-1 $\alpha$ and LOX expression in NSCLC*

In breast and colon cancers, hypoxia can raise LOX expression in a HIF-1 $\alpha$ -dependent mechanism (Erler et al., 2006; Pez et al., 2011), but it remains unknown in tumor tissues of NSCLC. To study whether LOX is associated with HIF-1 $\alpha$  in NSCLC, we performed the correlative analysis. The result showed that there was a significant correlation between HIF-1 $\alpha$  mRNA and LOX mRNA ( $r_{\text{pearson}} = 0.76$ ,  $p < 0.01$ , Figure 3). The similar result was also observed between HIF-1 $\alpha$  protein and LOX protein ( $r_{\text{pearson}} = 0.48$ ,  $p < 0.01$ , Table 3), which indicates that the increase in LOX expression is in keeping with the increase of HIF-1 $\alpha$  expression in tumor tissues of NSCLC.

#### *Overexpression of HIF-1 $\alpha$ and LOX in NSCLC has a negative impact on patient survival*

To investigate whether overexpression of HIF-1 $\alpha$  and LOX protein in NSCLC has an impact on patient survival, we performed survival curves using the Kaplan-Meier method. The clinical end point used was the time to PFS,

**Table 3. The Correlation Between LOX and HIF-1 $\alpha$  Protein in NSCLC Tumor Tissues**

	LOX expression		$r_{\text{pearson}}$	$p$ value
	Positive (n=49)	Negative (n=33)		
HIF-1 $\alpha$ expression				
Positive (n=46)	37	9	0.48	<0.01
Negative (n=36)	12	24		



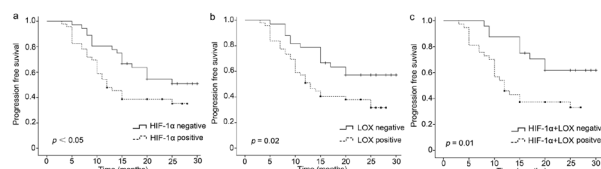

**Figure 4. Progression Free Survival of NSCLC Patients, According to HIF-1 $\alpha$  and LOX Protein Expression Status.** (a) The patients of HIF-1 $\alpha$  positive expression in tumor tissues had significantly poor prognosis compared with those of HIF-1 $\alpha$  negative expression ( $p < 0.05$ ). (b) The patients of LOX positive expression in tumor tissues had significantly poor prognosis compared with those of LOX negative expression ( $p = 0.02$ ). (c) Patients with both positive HIF-1 $\alpha$  and LOX expression had significantly poor prognosis than those with both negative HIF-1 $\alpha$  and LOX expression ( $p = 0.01$ )

including relapse, metastasis and death. High HIF-1 $\alpha$  expression was associated with a poor prognosis. The mean survival of negative expression of HIF-1 $\alpha$  in tumor tissues was 22.0 mo (95% CI: 19.1-25.0), while it was 16.2 mo (95% CI: 13.5-19.0) with positive expression of HIF-1 $\alpha$ . Log-rank analysis showed that there was a significant difference ( $p < 0.05$ , Figure 4a). Similarly, the positive LOX expression showed an inverse impact on survival. The mean survival of patients with negative LOX expression in tumor tissues was 22.5 mo (95% CI: 19.4-25.7), being significant longer than patients with positive LOX expression, which was 16.3 mo (95% CI: 13.6-18.9,  $p = 0.02$ , Figure 4b). Besides, the mean survival of patients with neither HIF-1 $\alpha$  nor LOX positive expression was 24.6 mo (95% CI: 20.8-27.3), significantly longer than those with both positive expression, which was 15.6 mo (95% CI: 12.6-18.5,  $p = 0.01$ , Figure 4c).

## Discussion

Recently, various combined-modality therapies, including surgery, chemotherapy, and radiation therapy, have improved the outcome of patients with NSCLC. However, NSCLC is still one of the most common carcinoma characterized by a high incidence of early recurrence and poor prognosis (al-Kattan et al., 1997; Siegel et al., 2012). With the development of molecular biology, the identification of reliable biomarkers for the early diagnosis, treatment and prognostic assessment would represent an important step in the clinical management of NSCLC. In solid tumors, hypoxia is a common phenomenon, and it is associated with poor prognosis regardless of therapy strategy (Birner et al., 2000; Bachtary et al., 2003), suggesting that it might be an important therapeutic target.

As previously published, HIF-1 $\alpha$  is overexpressed in many human malignancies and their metastases, compared with their paired normal tissues (Zhong et al., 1999; Zhang et al., 2010). However, association of HIF-1 $\alpha$  with clinicopathological characteristics and prognosis is inconsistent. Previous studies reported that HIF-1 $\alpha$  expression in NSCLC was marginally associated with histological types, T-stage and poor prognosis (Lee et al., 2003; Swinson et al., 2004). There are several possible reasons for the inconsistency. First, different laboratories used different kinds of antibodies. HIF-1 $\alpha$  protein expression was shown in nuclear or cytoplasmic staining by different groups. Second, the scoring strategies and cutoff values in studies are variable. Third, diversity of therapy strategy for NSCLC makes the value of HIF-1 $\alpha$  unclear.

In this study, we found that not only HIF-1 $\alpha$  mRNA, but also HIF-1 $\alpha$  protein was overexpressed in NSCLC compared with paired normal tissues. In addition, we found that overexpression of HIF-1 $\alpha$  was related to tumor size, lymph node metastasis and pathological stage. Kaplan-Meier analysis showed that the mean survival of patients without HIF-1 $\alpha$  protein expression in tumor tissues was significantly longer than those with HIF-1 $\alpha$  expression. These data suggested that overexpression of HIF-1 $\alpha$  protein in NSCLC may contribute to its progression. However, considering the inconsistent results, HIF-1 $\alpha$  may not be an effective predictor of prognosis in NSCLC.

Several studies have shown that overexpression of LOX was significantly associated with poorly differentiated, high grade tumors, increased recurrence rates and decreased overall survival (Stassar et al., 2001; Lapointe et al., 2004; Albinger-Hegyí et al., 2010). Similar results were observed in our study, we found that the expression of LOX was significantly higher in NSCLC tumor tissues than paired normal tissue. Furthermore, overexpression of LOX protein was significantly correlated with tumor size, lymph node involvement and pathological stage. Kaplan-Meier analysis showed that the patients with overexpression of LOX had a poorer PFS. However, the impact of LOX in NSCLC is still unclear because decreased LOX expression has been reported to be with advancing tumor stage in patients with bronchogenic carcinoma (Woznick et al., 2005). One possible explanation of this disparity may be the small sample size included in that study. Our findings agree well with several previous studies (Gao et al., 2010; Wilgus et al., 2011), which demonstrating that higher expression of LOX is associated with invasion and is a predictor of poor prognosis in lung adenocarcinoma.

Indeed, there have been developing evidences about corresponding mechanism of LOX on tumor biology. In breast cancer, in addition to local effects on invasion, secreted LOX is critical for the formation of the premetastatic niche by accumulating at the distant sites, cross-linking collagen IV in the basement membrane and promoting the recruitment of bone marrow derived cells that stimulate angiogenesis (Wong et al., 2011; Wong et al., 2012). LOX also facilitates colorectal cancer cell migration and adhesion through the hydrogen peroxide regulation of FAK and SRC signal pathways (Baker et al.,

2013). Similar to other solid tumors, knockdown of LOX with small interference RNA in hypoxic NSCLC cells induced the decrease of Snail and phosphorylated SRC expression, impairing the invasiveness and metastasis ability (Wei et al., 2012). Therefore, LOX might be a new biomarker of NSCLC progression.

In the present study, the correlation between HIF-1 $\alpha$  and LOX was also explored. Positive correlation between HIF-1 $\alpha$  and LOX was observed, indicating that they may be a crosstalk between HIF-1 $\alpha$  signal pathway and LOX signal pathway in NSCLC. Recently, several studies have shown that LOX is a direct target of HIF-1 $\alpha$  and is one of highest HIF-1 $\alpha$  regulated genes. Erler et al identified LOX as a target of HIF-1 $\alpha$  and showed LOX-mediated hypoxia induced invasion through cell-ECM adhesion and activation (Erler et al., 2006). LOX has been shown to mediate an induction of Epithelial-mesenchymal transition, owing to LOX being the target of HIF-1 $\alpha$  (Schietke et al., 2010). Moreover, in addition to establishing HIF-1 $\alpha$ -dependent LOX action on tumor, LOX could upregulate HIF-1 $\alpha$  protein expression in a manner requiring LOX-mediated hydrogen peroxide production in colorectal adenocarcinoma cells (Pez et al., 2011). Thus, HIF-1 $\alpha$  signal pathway and LOX signal pathway may act in synergy to promote the progression of NSCLC.

Our analysis of HIF-1 $\alpha$  and LOX in NSCLC patients may provide a valuable tool in elucidating tumor progression. However, our data still has week point that the conclusions of this study should be interpreted cautiously because of the small number included in our study. By taking into account the classical well-defined prognostic factors for NSCLC, our further studies will expand the number of patients with a longer follow-up to investigate the relationship between these biomarkers and aggressive and recurrent behavior of NSCLC.

In conclusion, our study demonstrates that HIF-1 $\alpha$  and LOX play a significant role in NSCLC, and showed that HIF-1 $\alpha$  and LOX were predictor factors of prognosis in NSCLC. Besides, there was positive correlation between HIF-1 $\alpha$  and LOX expression. However, the exact mechanism of crosstalk between HIF-1 $\alpha$  and LOX in NSCLC still needs to be further studied. A clearer interpretation of the mechanisms by which HIF-1 $\alpha$  and LOX contribute synergistically to NSCLC progression has the potential for novel anti-metastasis therapeutics.

## Acknowledgements

We declare that we have no conflict of interest.

## References

- al-Kattan K, Sepsas E, Fountain SW, et al (1997). Disease recurrence after resection for stage I lung cancer. *Eur J Cardiothorac Surg*, **12**, 380-4.
- Albinger-Hegyí A, Stoeckli SJ, Schmid S, et al (2010). Lysyl oxidase expression is an independent marker of prognosis and a predictor of lymph node metastasis in oral and oropharyngeal squamous cell carcinoma (OSCC). *Int J Cancer*, **126**, 2653-62.
- Bachtiary B, Schindl M, Potter R, et al (2003). Overexpression

- of hypoxia-inducible factor 1alpha indicates diminished response to radiotherapy and unfavorable prognosis in patients receiving radical radiotherapy for cervical cancer. *Clin Cancer Res*, **9**, 2234-40.
- Baker AM, Bird D, Lang G, et al (2013). Lysyl oxidase enzymatic function increases stiffness to drive colorectal cancer progression through FAK. *Oncogene*, **32**, 1863-8.
- Birner P, Schindl M, Obermair A, et al (2000). Overexpression of hypoxia-inducible factor 1alpha is a marker for an unfavorable prognosis in early-stage invasive cervical cancer. *Cancer Res*, **60**, 4693-6.
- Cheng JC, Klausen C, Leung PC (2013). Hypoxia-inducible factor 1 alpha mediates epidermal growth factor-induced down-regulation of E-cadherin expression and cell invasion in human ovarian cancer cells. *Cancer Lett*, **329**, 197-206.
- Erler JT, Bennewith KL, Nicolau M, et al (2006). Lysyl oxidase is essential for hypoxia-induced metastasis. *Nature*, **440**, 1222-6.
- Gao Y, Xiao Q, Ma H, et al (2010). LKB1 inhibits lung cancer progression through lysyl oxidase and extracellular matrix remodeling. *Proc Natl Acad Sci USA*, **107**, 18892-7.
- Giatromanolaki A, Koukourakis MI, Sivridis E, et al (2001). Relation of hypoxia inducible factor 1 alpha and 2 alpha in operable non-small cell lung cancer to angiogenic/molecular profile of tumours and survival. *Br J Cancer*, **85**, 881-90.
- Gu CD, Osaki T, Oyama T, et al (2002). Detection of micrometastatic tumor cells in pN0 lymph nodes of patients with completely resected nonsmall cell lung cancer: impact on recurrence and Survival. *Ann Surg*, **235**, 133-9.
- Hiraki M, Kitajima Y, Kai K, et al (2012). Knockdown of hypoxia-inducible factor-1alpha accelerates peritoneal dissemination via the upregulation of MMP-1 expression in gastric cancer cell lines. *Exp Ther Med*, **4**, 355-62.
- Hirami Y, Aoe M, Tsukuda K, et al (2004). Relation of epidermal growth factor receptor, phosphorylated-Akt, and hypoxia-inducible factor-1alpha in non-small cell lung cancers. *Cancer Lett*, **214**, 157-64.
- Hung JJ, Yang MH, Hsu HS, et al (2009). Prognostic significance of hypoxia-inducible factor-1alpha, TWIST1 and Snail expression in resectable non-small cell lung cancer. *Thorax*, **64**, 1082-9.
- Lapointe J, Li C, Higgins JP, et al (2004). Gene expression profiling identifies clinically relevant subtypes of prostate cancer. *Proc Natl Acad Sci USA*, **101**, 811-6.
- Lee CH, Lee MK, Kang CD, et al (2003). Differential expression of hypoxia inducible factor-1 alpha and tumor cell proliferation between squamous cell carcinomas and adenocarcinomas among operable non-small cell lung carcinomas. *J Korean Med Sci*, **18**, 196-203.
- Le QT, Kong C, Lavori PW, et al (2007). Expression and prognostic significance of a panel of tissue hypoxia markers in head-and-neck squamous cell carcinomas. *Int J Radiat Oncol Biol Phys*, **69**, 167-75.
- Park S, Ha SY, Cho HY, et al (2011). Prognostic implications of hypoxia-inducible factor-1alpha in epidermal growth factor receptor-negative non-small cell lung cancer. *Lung Cancer*, **72**, 100-7.
- Payne SL, Hendrix MJ, Kirschmann DA (2007). Paradoxical roles for lysyl oxidases in cancer--a prospect. *J Cell Biochem*, **101**, 1338-54.
- Pez F, Dayan F, Durivault J, et al (2011). The HIF-1-inducible lysyl oxidase activates HIF-1 via the Akt pathway in a positive regulation loop and synergizes with HIF-1 in promoting tumor cell growth. *Cancer Res*, **71**, 1647-57.
- Sahlgren C, Gustafsson MV, Jin S, et al (2008). Notch signaling mediates hypoxia-induced tumor cell migration and invasion. *Proc Natl Acad Sci USA*, **105**, 6392-7.
- Schietke R, Warnecke C, Wacker I, et al (2010). The lysyl oxidases LOX and LOXL2 are necessary and sufficient to repress E-cadherin in hypoxia: insights into cellular transformation processes mediated by HIF-1. *J Biol Chem*, **285**, 6658-69.
- Schito L, Rey S, Tafani M, et al (2012). Hypoxia-inducible factor 1-dependent expression of platelet-derived growth factor B promotes lymphatic metastasis of hypoxic breast cancer cells. *Proc Natl Acad Sci USA*, **109**, E2707-16.
- Siegel R, DeSantis C, Virgo K, et al (2012). Cancer treatment and survivorship statistics, 2012. *CA Cancer J Clin*, **62**, 220-41.
- Siegel R, Ward E, Brawley O, et al (2011). Cancer statistics, 2011: the impact of eliminating socioeconomic and racial disparities on premature cancer deaths. *CA Cancer J Clin*, **61**, 212-36.
- Stassar MJ, Devitt G, Brosius M, et al (2001). Identification of human renal cell carcinoma associated genes by suppression subtractive hybridization. *Br J Cancer*, **85**, 1372-82.
- Stewart GD, Nanda J, Brown DJ, et al (2009). NO-sulindac inhibits the hypoxia response of PC-3 prostate cancer cells via the Akt signalling pathway. *Int J Cancer*, **124**, 223-32.
- Swinson DE, Jones JL, Cox G, et al (2004). Hypoxia-inducible factor-1 alpha in non small cell lung cancer: relation to growth factor, protease and apoptosis pathways. *Int J Cancer*, **111**, 43-50.
- Tammali R, Saxena A, Srivastava SK, et al (2011). Aldose reductase inhibition prevents hypoxia-induced increase in hypoxia-inducible factor-1alpha (HIF-1alpha) and vascular endothelial growth factor (VEGF) by regulating 26 S proteasome-mediated protein degradation in human colon cancer cells. *J Biol Chem*, **286**, 24089-100.
- Volm M, Koomagi R (2000). Hypoxia-inducible factor (HIF-1) and its relationship to apoptosis and proliferation in lung cancer. *Anticancer Res*, **20**, 1527-33.
- Wei L, Song XR, Sun JJ, et al (2012). Lysyl oxidase may play a critical role in hypoxia-induced NSCLC cells invasion and migration. *Cancer Biother Radiopharm*, **27**, 672-7.
- Wilgus ML, Borczuk AC, Stoopler M, et al (2011). Lysyl oxidase: a lung adenocarcinoma biomarker of invasion and survival. *Cancer*, **117**, 2186-91.
- Wong CC, Gilkes DM, Zhang H, et al (2011). Hypoxia-inducible factor 1 is a master regulator of breast cancer metastatic niche formation. *Proc Natl Acad Sci USA*, **108**, 16369-74.
- Wong CC, Zhang H, Gilkes DM, et al (2012). Inhibitors of hypoxia-inducible factor 1 block breast cancer metastatic niche formation and lung metastasis. *J Mol Med (Berl)*, **90**, 803-15.
- Woznick AR, Braddock AL, Dulai M, et al (2005). Lysyl oxidase expression in bronchogenic carcinoma. *Am J Surg*, **189**, 297-301.
- Zhang JJ, Wu HS, Wang L, et al (2010). Expression and significance of TLR4 and HIF-1alpha in pancreatic ductal adenocarcinoma. *World J Gastroenterol*, **16**, 2881-8.
- Zhao T, Gao S, Wang X, et al (2012). Hypoxia-inducible factor-1alpha regulates chemotactic migration of pancreatic ductal adenocarcinoma cells through directly transactivating the CX3CR1 gene. *PLoS One*, **7**, e43399.
- Zhong H, De Marzo AM, Laughner E, et al (1999). Overexpression of hypoxia-inducible factor 1alpha in common human cancers and their metastases. *Cancer Res*, **59**, 5830-5.